

Case of months 2

MH.Nikoo MD

MV. Jorat MD

SH.ShahrZAD MD

100 mm/s



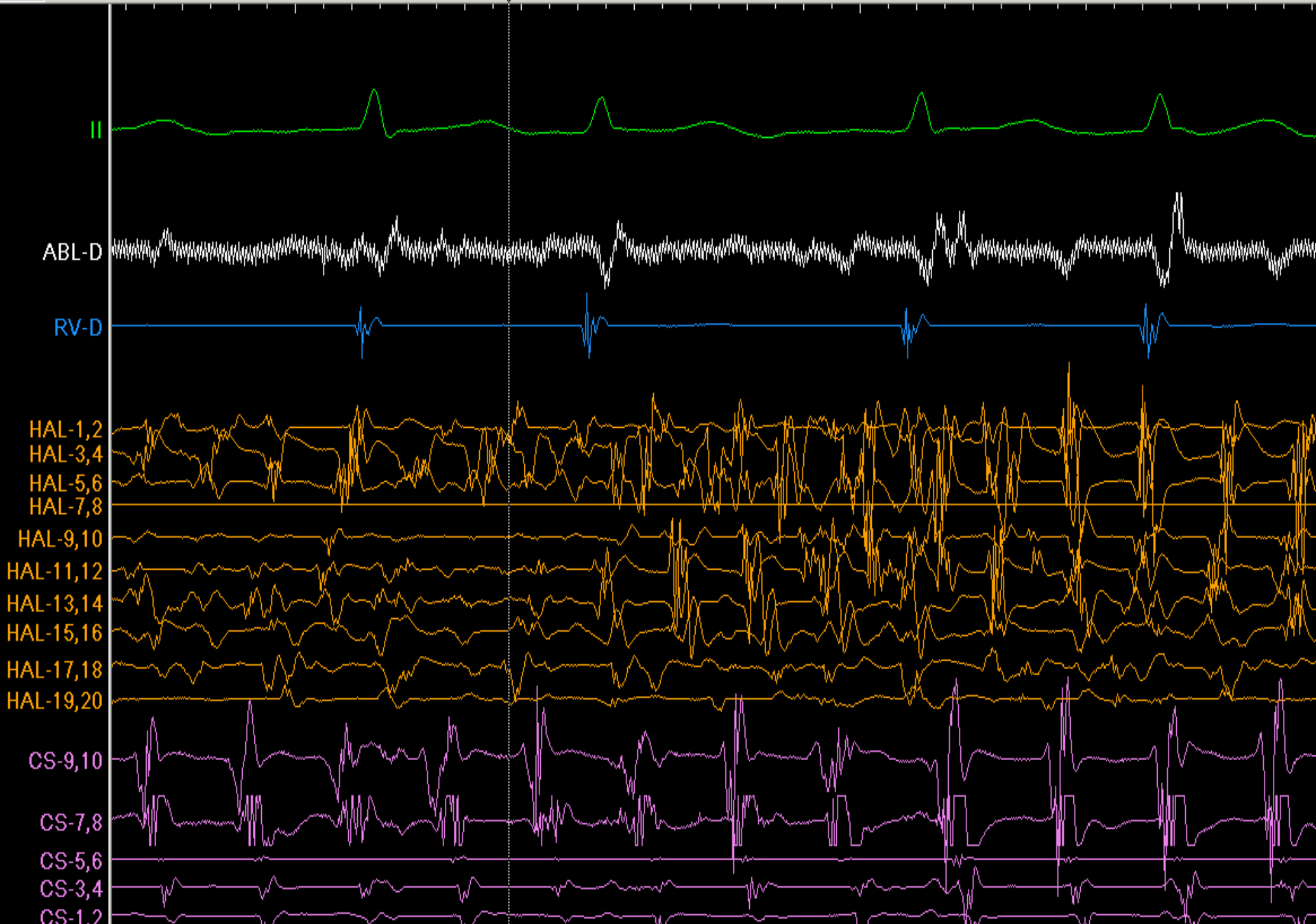

- A 42 y/o male , PV isolation 6 months back, suffered from repeated episodes of AF
- This tracing taken in cath. Lab. What is your plan